

Postpartum Acquired Hemophilia A: Case Report and Literature Review

Daniela de Oliveira Werneck Rodrigues^{1*}, Irtis de Oliveira Fernandes Junior², Adriana Aparecida Ferreira¹, Lysla Cardoso Sudário², Bruno Almeida Rocha Maciel², Dandara Emery Morais Sana², Nathalia Chebli de Abreu² and Maisa Marques Magalhães²

¹Fundação Hemominas, Brazil

²Fellows of scientific initiation of the Medical School, Brazil

*Corresponding author: Daniela de Oliveira Werneck Rodrigues, Hemominas Juiz de Fora Foundation MG Rua Barão de Cataguases, Juiz de Fora-MG, Brazil, Tel: +55 32 999796484 3126; Fax: 32 3257 3100; E-mail: danielawerneckhemato@hotmail.com; daniela.werneck@hemominas.mg.gov.br

Received date: 03 Jun 2017; Accepted date: 08 Sep 2017; Published date: 14 Sep 2017.

Citation: Rodrigues DO, Júnior I, Ferreira AA, Sudário LC, Rocha Maciel BA, et al. (2017) Postpartum Acquired Hemophilia A: Case Report and Literature Review. J Blood Disord Med 2(1): doi <http://dx.doi.org/10.16966/2471-5026.117>

Copyright: © 2017 Rodrigues DO, et al. This is an open-access article distributed under the terms of the Creative Commons Attribution License, which permits unrestricted use, distribution, and reproduction in any medium, provided the original author and source are credited.

Abstract

Acquired Hemophilia A is a rare entity, resulting from the production of autoantibodies against factor VIII of the coagulation process. The presence of these autoantibodies, usually idiopathic, may be related to autoimmune conditions, drugs, neoplastic diseases and pregnancy. The diagnosis involves clinical aspects and laboratory findings, such as prolonged activated partial thromboplastin time, decreased levels of factor VIII and the presence of autoantibodies against it. The clinical manifestations of Acquired Hemophilia A are characterized by mucous-cutaneous, intramuscular, and/or postpartum bleeding. The treatment for Acquired Hemophilia A includes immunosuppressant drugs, reducing hemorrhages and intervening on the etiology of the inhibitor's production. The authors report a case of Acquired Hemophilia A associated with pregnancy with several muco-cutaneous hemorrhagic manifestations and intramuscular hematomas with excellent response to the use of immunosuppressants.

Keywords: Hemophilia A; Acquired hemophilia A; Immunosuppression; Inhibitor; Factor VIII

Introduction

The most frequent causes of post-partum bleeding (more than 500 ml of blood through the vagina in 24 hours) are related to uterine atony (68% of cases), placental retention (28.3%) and perineal and birth canal lesion (3%) [1-3]. Coagulation disorders are responsible for 0.5% of the causes of bleeding during the puerperium and should be taken into account whenever the parturient does not respond to uterine atony treatment (uterotonics, uterine tamponade, clamping or arterial embolism), and there is no placental remnants and signs of birth canal lesion [4-6].

The hemostasis disorders related to postpartum bleeding are: HELLP syndrome, Von Wille brand disease, coagulation factors deficiency (VII, VIII, XI, XIII and fibrinogen), Glanzmann thrombasthenia, Bernard-Soulier syndrome, gray platelets syndrome, Acquired Hemophilia A (AHA) and others [2,7]. AHA is a rare autoimmune entity, marked by the presence of autoantibody against factor VIII of coagulation [8-11].

AHA affects 1.2 to 1.4 per million people a year, being more common in men over 60. As well as in the hereditary form of haemophilia, AHA can occur in all ethnic groups and has a worldwide prevalence. Acquired hemophilia typically presents in middle age and beyond and rarely arises in childhood [12]. In the 20-30 age groups, it is more prevalent among women, because of the relationship with pregnancy and the puerperal period, with a frequency of 7-21%. During pregnancy and puerperium, AHA can manifest through cutaneous, vaginal and retroperitoneal bleeding [13-18].

The possible etiologies for AHA are described in (Table 1). Regarding malignant neoplasm, lung and intestine tumors are the most causes related to AHA development [15,16].

AHA is diagnosed through the presence of bleeding and the increase of activated partial thromboplastin time, without changes in platelet count, prothrombin time and thrombin time. The plasma level of factor

VIII is low and there are inhibitors against this factor. The presence of the inhibitor is generally confirmed using a blood clotting assay called the Bethesda Inhibitor Assay. Antibody levels can be performed using this test and is described as the number of Bethesda units (UB). The exclusion of positive results of lupus anticoagulant is recommended, considering the possibility of cross reactions and false-positives that might interfere with laboratory analysis of inhibitors against factor VIII [19-21].

The investigation of drug use should be judicious regarding the use of anticoagulants such as heparin and antiplatelet agents (acetylsalicylic acid and clopidogrel) that may compromise the evaluation of hemostasis [15,22].

The treatment for AHA aims to remove the triggering factor, control bleeding and eradicate the inhibitors. Bleedings can be controlled with the use of coagulation factors, such as activated prothrombin complex concentrate and recombinant activated factor VII. The risk of thromboembolic events (heart attack, venous thromboembolism, and strokes) should be considered when activated coagulation factors are used [12,13,15,23].

Tranexamic acid, which is an inhibitor of fibrinolysis, can be used alone or associated with rFVIIa in bleeding control [13]. Inhibition and control of antibodies against FVIII is done with the prescription of immunosuppressant's, with corticosteroids being the drug of choice. The recommended dose of prednisone is 1 mg/kg/day. This treatment is effective in most of the cases and should be maintained until the total disappearance of the antibodies against FVIII [22-24].

Corticotherapy can be used combined with other cytotoxic agents, such as cyclophosphamide, azathioprine, cyclosporine, vincristine, mycophenolate, and others. Currently, the use of rituximab, anti-CD20 monoclonal antibody, has been described in the drug approach of AHA. Rituximab is a recognized therapy for the treatment of proliferative hematological and autoimmune diseases [22-25].

Table 1: AHA causes

Pregnancy and post-partum	Allergic reactions on drug	Solid Tumors
Autoimmune diseases	penicillin's and derivatives	Prostate
Systemic lupus erythematosus	Sulfamides and quinolones	Lung
Rheumatoid arthritis	Griseofulvin	Colon
Multiple sclerosis	Phenytoin	Pancreas
Temporal Arthritis	Chloramphenicol	Stomach
Sjögren's Syndrome	Methyldopa	Bile ducts
Autoimmune Hemolytic Anemia	Levodopa	Uterine cervix
Good Pasture syndrome	Interferon alpha	Head and neck
	BCG vaccine	Breast
Myasthenia Graves		Melanoma
Graves's disease	Clopidogrel	Kidney
Autoimmune hypothyroidism	Antidepressants	Respiratory disease
Inflammatory Bowel Disease	Hydralazine	Asthma
Idiopathic thrombocytopenic purpura	Acetaminophen	COPD
Hematological diseases	Diabetes	Dermatological diseases
Waldestron's disease	Acute hepatitis virus infection	Psoriasis
Leukemia	B Hepatitis	Pemphigus
LLC	C Hepatitis	
Hodgkin disease	H Hepatitis	
Myelofibrosis		
Multiple myeloma		
Myelodisplasic syndrome		
Source: Mingot (2017) with permission		

Women who develop postpartum AHA may present spontaneous resolution of the condition, however immunosuppressive therapy substantially reduces the time to progress and the number of hemorrhagic complications associated with AHA.

Patients should be followed for up to one year after remission of hemophilia considering the risk of recurrence [26,27].

The aim of this case report on acquired postpartum haemophilia is to draw attention to a disease that, although rare, should be considered in case of unusual postpartum bleeding due to the possibility of complications and even death [12,28].

Case Report

A 34-years-old Caucasian female, in your first pregnancy, underwent cesarean delivery in April of 2015 without complications. Forty days later she developed spontaneous hematomas manifested on legs with progressive worsening, besides intramuscular bleedings on the back, forearm, peri-malleolar region and thighs.

Her past medical history included an oophorectomy and a breast implant, without bleeding complications. She had no personal or family history of the hematologic or autoimmune disease. The physical examination found bruises on the right medial peri-malleolar region, on the left forearm, and on the back (Figure 1). The obstetrician service referred her to the hematological investigation.

The patient was admitted to the coagulopathy service at Fundação Hemominas in May of 2015. The laboratory screening tests for coagulation disorders showed an increase of aTTP by its own (Table 2). A plasma dosage of factor VIII, factor IX and Von-Willebrand factor was performed,

followed by an examination for the presence of inhibitors against factor VIII. With the reduction of factor VIII levels (3.5%) and the presence of inhibitors against it (Inhibitors title:10UI Bethesda), the possibility of AHA was considered. The diagnosis of Von Willebrand disease or platelet disorders was disregarded. Research on the presence of lupus anticoagulant, antiphospholipid antibody syndrome, autoimmune diseases (anti-nuclear factor, Anti-DNA, anti-SM, anti-RNP and rheumatoid factor), infectious diseases (human immunodeficiency virus, C and B hepatitis, syphilis), research on paroxysmal nocturnal hemoglobinuria (CD55/CD59/Flair), screening for neoplasms (carcinogenic antigen, CA 19.9, CA 15.3, CA 125 and lactate dehydrogenase) were negative.

The patient was treated with prednisone 1 mg/kg/d plus tranexamic acid and showed a gradual and total improvement. There was a normalization of plasma levels of Factor VIII, without the presence of inhibitors against FVIII (Table 3). The last control was performed in March of 2017 when the patient was asymptomatic (Figure 2).

Table 2: Test for diagnosis and investigation

Initial Exams		Normal Values
Activity of Prothrombin	13s (13) 100%	100%
Fibrinogen	430 mg/dL	175-450 mg/dL
Partial Thromboplastin time	54s (28)	28-38s
activated (a PTT)		
Test for diagnosis		
aPTT	62s (28)	28-38s
FVIII	3,50%	50-150%
FIX	124%	50-130%
Inhibitor of factor VIII	10 UB*	Negative 0 UB
		Low title<5 UB
		High title>5 UB
Source: authors		
UB*: Bethesda Units		

Table 3: Follow-Up Tests

	jul/15	aug/15	oct/15	dec/15	jan/16
Inhibitor	2.5 UB*	negative	negative	negative	negative
Factor VIII	3.5%	8.0%	12%	35%	50%
aPTTa	62.5 (30)	46.5 (31)	35.8 (27.3)	34.8 (28.2)	32 (28)
Source: authors					
*UB = Bethesda Units					



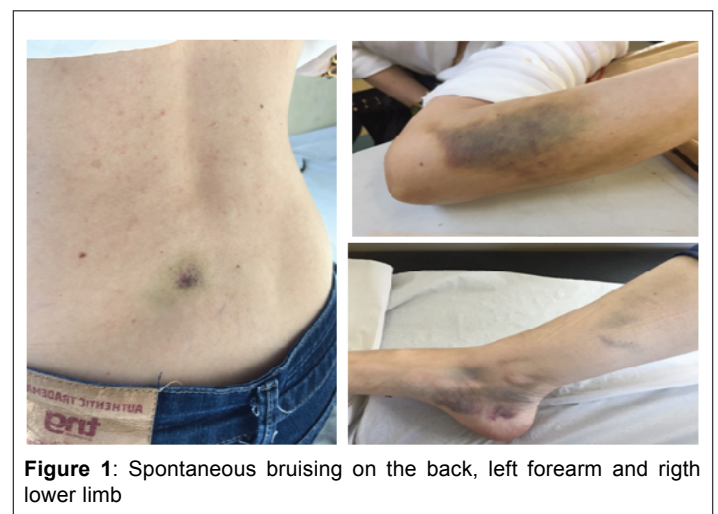

Figure 1: Spontaneous bruising on the back, left forearm and right lower limb



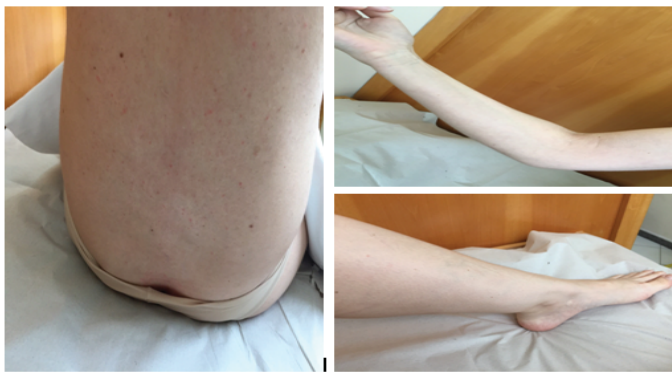

Figure 2: Resolution of the hemorrhage after corticotherapy

Discussion

AHA is a rare coagulation disorder marked by a decrease in plasma FVIII levels due to the presence of an active inhibitor against it, manifested clinically through muco-cutaneous and intramuscular bleeding, which makes it different from congenital hemophilia A, in which hemarthrosis is more common [8,12,13,24,29,30].

Several etiologies are known to produce antibodies against FVIII such as pregnancy, drugs, autoimmune diseases and malignant neoplasms.

Treatment for AHA involves control of bleeding, elimination of the causative factor that precipitated the production of antibodies against factor VIII, and reduction of plasma levels of the inhibitor through immunosuppressive therapy [23,26,31].

AHA occurs rarely, but develops suddenly and occasionally presents with life-threatening bleeding, with a high mortality rate, estimated between 9 to 33% [23], it has decreased in tandem with the advancement of therapeutic interventions since the 1980s. The late morbidity and mortality are more associated with the secondary effects of the immunosuppressive drugs used for the eradication of the inhibitor [12,23].

The authors report a case of AHA with the positivity of inhibitors against factor VIII related to gestation/postpartum period. The clinical manifestation was through cutaneous and intramuscular bruises made evident 40 days postpartum, a period comprehended within the expected range, up to the second month of the puerperium, according to Poblet 2015 [12,23,32], Sebastian described et al. [18], a similar case of AHA during pregnancy, manifesting through multiple and large bruises on the legs. Other studies, as in Sheetala 2013 and Lee 2011, show distinct manifestations, such as excessive vaginal bleeding during the puerperium [17].

Mo and Bao presented two cases of severe AHA in Chinese women in 2017, one of these women developed this disorder in the setting of possible parvovirus B19 infection, and the other woman failed to respond to usual first-line therapies despite exhibiting a less severe clinical course, illustrating the varied but potentially stubborn behavior of this disorder [27].

In our case, there was no personal or family history of bleedings, which is expected and common in AHA, as described by Lee 2011. The examination for the neoplastic and autoimmune disease was negative. The woman was treated with prednisone 1 mg/kg/day, with excellent results [24,29,33].

Conclusion

Although rare, it is important to consider the diagnosis of AHA for cases of puerperal bleeding in which the treatment based on its most common causes (uterine atony, the presence of placental remnants or birth canal lesion) is unsatisfactory. To improve the forecast, an early diagnosis that facilitates appropriate treatment in time is fundamental. It is essential to disseminate knowledge about this entity among the global medical professionals.

Acknowledgement

To Dr. Maria Eva Mingot-Castellanos for the contribution.

Conflict of Interest

The authors declare that there is no conflict of interests regarding the publication of this paper.

References

1. Bagierr RAA, Vicente GS, Santos JA, Cabalero MHC, Barbosa HM, et al. (2011) Postpartum hemorrhage: prevention and management. *Arq Med Hosp Fac Cienc Med Santa Casa São Paulo* 56: 96-101.
2. James AH, Cooper DL, Paidas MJ (2015) Hemostatic assessment, treatment strategies, and hematology consultation in massive postpartum hemorrhage: results of a quantitative survey of obstetrician-gynecologists. *Int J Womens Health* 7: 873-881.
3. Borna S, Hanstoushzadeh S (2007) Acquired Hemophilia as a cause of Primary Postpartum Hemorrhage. *Arch Iranian Med* 10: 107-110.
4. Mousa HA, Blum J, Abou El Senoun G, Shakur H, Alfirevic Z (2014) Treatment for primary postpartum haemorrhage. *Cochrane Database Syst Rev* 13.
5. Martin E, Legendre G, Bouet PE, Cheve MT, Multon O, et al. (2015) Maternal outcomes after uterine balloon tamponade for postpartum hemorrhage. *Acta Obstet Gynecol Scand* 94: 339-404.
6. Smit M, Chan KL, Middeldorp JM, Roosmalen JV (2014) Postpartum Haemorrhage in midwifery care in the Netherlands: validation of quality indicators for midwifery guidelines. *BMC Pregnancy Childbirth* 14: 397.
7. Rezende SM (2010) Disorders of homeostasis: bleeding disorders. *Rev Med Minas Gerais* 20: 534-553.
8. Burish MJ, Aysenne A, Singh V (2014) Multifocal subdural hematomas as the presenting sign of Acquired Hemophilia A: a case report. *BMC Res Notes* 7:134.
9. Collins P, Baudo F, Knebel P, Lévesque H, Nemes L, et al. (2012) Immunosuppression for Acquired Hemophilia A: results from the European Acquired Haemophilia Registry (EACH2). *Blood* 120: 47-55.
10. Collins PW (2012) Therapeutic challenges in Acquired factor VIII deficiency. *Hematology Am Soc Hematol Educ Program* 369-374.
11. Kyan TZ, Jayarane S, Bee PC, Chin EFM (2013) Acquired Factor VIII Inhibitors: Three Cases. *Turk J Haematol* 30: 76-80.
12. Barg AA, Livnat T, Kenet G (2017) An extra X does not prevent acquired hemophilia - Pregnancy-associated acquired hemophilia A. *Thromb Res* 1: 82-85.
13. Giangrande P (2012) Acquired Hemophilia. *Federación Mundial de Hemofilia* 38: 1-7.
14. Franchini M, Lippi G (2008) Acquired factor VIII inhibitors. *Blood* 112: 250-255.
15. Mulliez SM, Vantilborgh A, Devreese KM (2014) Acquired Hemophilia: a case report and review of the literature. *Int J Lab Hematol* 36: 398-407.

16. Mingot E () Acquired Hemophilia: basic fetuses and clinical experience. VII Cursode Trombosis Y Hemostasia/Livro de ponencias.
17. Seethala S, Gaur S, Enderton E, Corral J (2013) Postpartum Acquired Hemophilia: a rare cause of postpartum Hemorrhage. *Cases Report in Hematology* 1-2.
18. Sebastian A, Misterska-Skóra M, Podolak-Dawidziak M, Szmyrka-Kaczmarek M, Sebastian M, et al. (2015) Pregnancy exacerbates complications of Acquired Hemophilia in a patient with systemic lupus erythematosus. *Postepy Dermatol Alergol* 32: 235-238.
19. Erdem O, Ayyildiz O, Aybak M (2012) Acquired Inhibitors to Coagulation Factors in a male patient with Systemic Lupus Erythematosus: a case report and review of the literature. *Int J Hematol and Onc* 22: 120-24.
20. Franchini M, Castaman G, Coppola A, Santoro C, Zanon E, et al. (2015) Acquired inhibitors of clotting factors: AICE recommendations for diagnosis and management. *Blood Transfus* 13: 498-513.
21. W Collian P, Chalmers E, Hart D, Jennings I, Liesner R, et al. (2013) Diagnosis and management of Acquired coagulation inhibitors: a guideline from UKHCDO. *Br J Haematol* 162: 758-773.
22. Jabain M, Leissing CA, Kruse-Jarres R (2015) Acquired Hemophilia A: emerging treatment options. *J Blood Med* 6: 143-150.
23. Mingot-Castellano ME, Núñez Ramiro and Rodriguez-Martorell FJ (2017) Acquired haemophilia: Epidemiology, clinical presentation, diagnosis and treatment. *Med Clin* 148: 314-322.
24. Franchini M, Vaglio S, Marano G, Mengoli C, Gentili S, et al. (2017) Acquired Hemophilia A: a review of recent data and new therapeutic options. *Hematology* 22: 514-520.
25. Wermke M, Bonin MV, Gehrisch S, Siegert G, Ehninger G, et al. (2010) Successful eradication of Acquired factor-VIII-inhibitor using single low-dose rituximab. *Haematologica* 95: 521-22.
26. Vázquez DA (2010) Acquired Hemophilia A. *Rev Cubana Hematol Inmunol Hemoter* 26: 174-185.
27. Freire M, Teodoro RB, Nogueira DA, Rita DPC, Filho ER, et al. (2009) Acquired Hemophilia associated with rheumatoid arthritis. *Rev Bras de Reumatol* 49: 302-307.
28. Chaari M, Bouhlel R, Kallel S, Aïdi Z, Makni F, et al. (2012) Postpartum Acquired Hemophilia A with fatal outcome: a case report. *Ann Biol Clin (Paris)* 70: 741-746.
29. Tiede A, Klamroth R, Scharf RE, Trappe RU, Holstein K, et al. (2015) Prognostic factors for remission of and survival in Acquired Hemophilia A (HAA): results from the GTH-AH01/2010 study. *Blood* 125: 1091-1097.
30. Marquardt L, Haubelt H, Gass S, Grau A (2009) Intracranial hemorrhage in Acquired Hemophilia. *Neurologia Medico-Chirurgica* 49: 93-95.
31. Mo L, Bao GC (2017) Acquired factor VIII deficiency: two case reports and a review of literature. *Exp Hematol Oncol* 6: 8.
32. Cabezas PMA, Pérez GR, Argiz MA, Quintero MY (2012) Postpartum Acquired Hemophilia A: a case report. *Revista Finlay* 2: 173-178.
33. Lee KS, Shim YJ, Jang KM, Hyun SY (2014) Second case postpartum Acquired Hemophilia A in a Korean female. *Blood Res* 49: 205-207.